

Recognizing A Seborrheic Keratosis And Why It Matters: Dr Hendi & Associates: Skin Cancer Specialists To resolve this problem proactively, normal skin contact a skin specialist are advised. By keeping track of any kind of changes in the skin's problem or discovering new sores early, ideal actions can be taken if needed. Usually beginning as little, harsh bumps, SKs have a tendency to at some point enlarge and develop a warty surface area. Most are brownish, yet these developments vary in color from light tan to black. Some SKs measure a portion of an inch; others are larger than a half-dollar.

- In prone people, these contact irritants can trigger itching, redness, and blisters that is referred to as allergic contact dermatitis.
- Go over any kind of interest in your doctor before undertaking treatment.
- Most often basing on the breast and back, SKs additionally can be discovered on the scalp, face, neck, or virtually anywhere on the skin.
- There are a number of treatment options to eliminate seborrheic keratosis.
- In the United States, skin cancer cells is raising in all races.

When a seborrheic keratosis lesion has actually been diagnosed and gotten rid of by a skin doctor in an outpatient [Non-Surgical Fat Reduction with Lipo Freeze 2U Birmingham](#) setup, many individuals will certainly not require continuous therapy. The removal process generally includes easy procedures such as cryosurgery (cold), electrocautery (burning), or curettage (scraping). These approaches properly get rid of the sores without leaving any considerable scars. In cases where there is unpredictability about the diagnosis or if other skin problem with similar looks such as sores require to be dismissed, a biopsy may be carried out. A biopsy entails taking a tiny sample of cells from the afflicted area for further examination under a microscopic lense. This treatment enables the pathologist to assess the cells and validate whether they follow seborrheic keratosis. Electrosurgery involves numbing (numbing) the growth and using an electric present to cauterize (melt) the development. A scoop-shaped surgical tool, a curette is utilized to remove the treated sore. There may be very little blood loss, which is regulated by using stress or a blood-clotting chemical. Occasionally just electrosurgery or curettage is needed. There seems to be a correlation between higher prices of long-term sun direct exposure and raised occurrence prices of seborrheic keratosis.

Other Skin Conditions

Just how to stop seborrheic keratosis from developing?

There is no recognized means to stop seborrheic keratoses, as they have a tendency to enhance with age and might be genetic. Normal skin checks can aid keep track of any new growths.

Individuals with a family history of this benign skin sore are more likely to establish it themselves. While seborrheic keratoses are normally harmless and do not position any kind of substantial wellness threats to people, it is essential to distinguish them from deadly skin sores or growths. Seborrheic keratosis, a type of benign skin lesion, can occasionally be a nuisance because it impacts visible areas of our body and can occasionally become inflamed. In this article, our St. Louis skin doctors at Mid-County Dermatology situated at Missouri Baptist Medical Center supply info concerning seborrheic keratosis. The only areas where seborrheic keratoses won't form are the hands of the hands and soles of the feet.

Locate Your Care

They vary in size, varying from really little to bigger than a centimeter in diameter. Your skin modifications are entitled to attention-- yet manual concern. Understanding and timely treatment are the best following actions. A biopsy is the only way to definitively rule out cancer cells if the diagnosis is uncertain. This information does not change the recommendations of a physician. Healthwise, Incorporated, disclaims any service warranty or obligation for your use this information. While SKs can appear like these sores, there are distinctions that help skin doctors distinguish seborrheic keratoses from other sores. A seborrheic keratosis is a noncancerous skin development. They can range in color from light tan to dark brownish or black. Elements such as irregular discussion, quick development, or uncommon functions of the sores might prompt them to suggest a biopsy. Clients who select to have their seborrheic keratoses got rid of commonly experience itching or pain if they rub against apparel. Patients can have seborrheic keratoses treated with one of a number of techniques, including cryosurgery, electrosurgery, curettage, and shave removal. Seborrheic keratoses are either flat or a little elevated bumps that may appear to be stuck or pasted on to the skin. They can be found in numerous shades, ranging from white, yellow, or light tan to brown and black.



The Difference Between Moles and Skin Tags



Mole



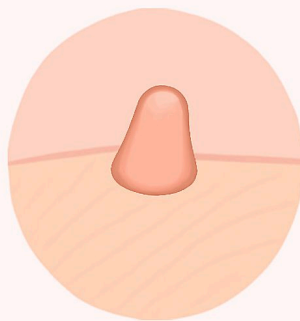

Skin Tag