

*Things to note when monitoring those moles*

## What does cancerous mole look like?



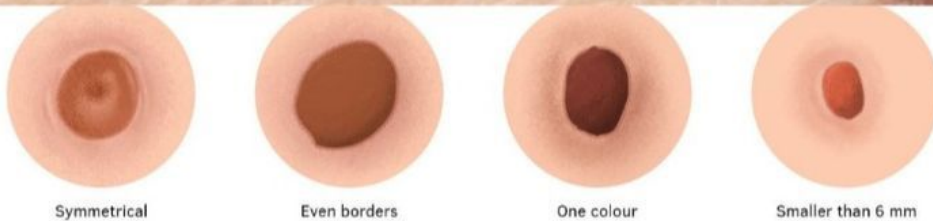

Features of melanoma



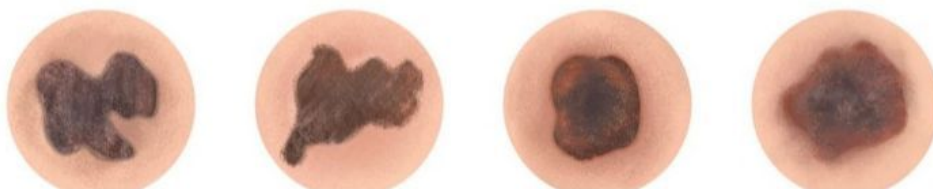

|                 | <b>A</b><br>Asymmetry                                                                               | <b>B</b><br>Border                                                                                        | <b>C</b><br>Color                                                                                      | <b>D</b><br>Diameter                                                                                         | <b>E</b><br>Evolving                                                                                                      |
|-----------------|-----------------------------------------------------------------------------------------------------|-----------------------------------------------------------------------------------------------------------|--------------------------------------------------------------------------------------------------------|--------------------------------------------------------------------------------------------------------------|---------------------------------------------------------------------------------------------------------------------------|
| <b>NORMAL</b>   | 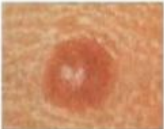 <br>Symmetrical  | 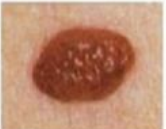 <br>Borders Are Even   | 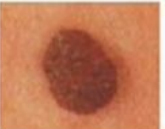 <br>One Color       | 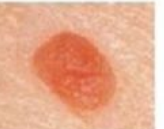 <br>Smaller Than 1/4 Inch | 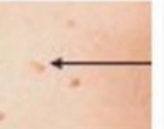 <br>Ordinary Mole                     |
| <b>MELANOMA</b> | 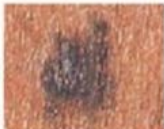 <br>Asymmetrical | 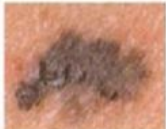 <br>Borders Are Uneven | 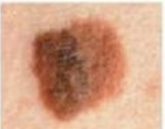 <br>Multiple Colors | 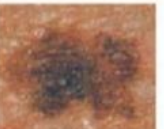 <br>Larger Than 1/4 Inch  | 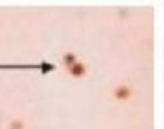 <br>Changing in Size, Shape and Color |

Benign Skin Developments Dermatology Any brand-new moles or modifications in existing moles ought to be examined by your doctor right away. Your healthcare provider can inspect you for indicators of skin cancer cells as component of your normal wellness examinations. Moles and skin growths are a type of pigmented mark that can appear anywhere on the body. Lots of people have some kind of skin marks, such as blemishes and moles.

## How to inform if a skin lesion is benign?

1. Balance in shape, colour and structure. Stable or gradually evolving. Absence of
2. spontaneous bleeding (blood loss or ulceration may result from current injury).

# Before Milia Extraction



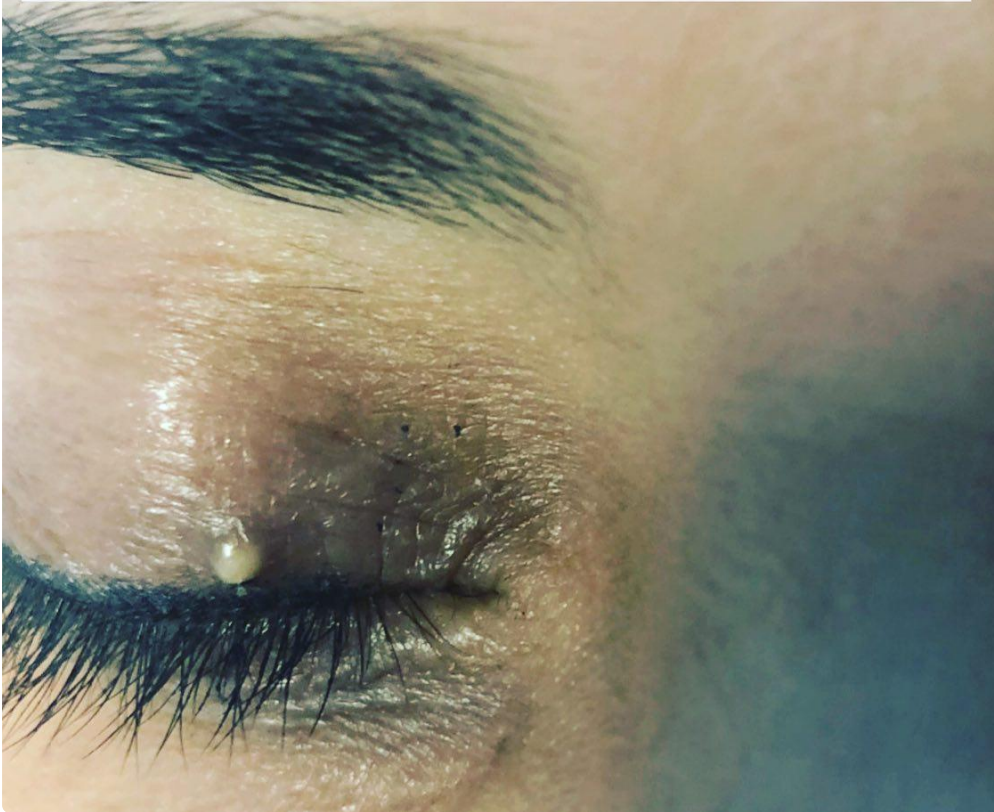

## Age Areas And Melasma

Threat aspects for premalignant skin lesions include chronic sunlight direct exposure or tanning bed use, reasonable skin, light eyes, red or blonde hair, a background of sunburns, advancing age, and immunosuppression. Dr Tanja Phillips works as a dermatologist that focuses on non-cancerous skin lesions Her clinic in addition to her professional team delivers sophisticated therapy via cutting-edge modern technology while keeping gentle procedures. Dr Phillips executes precise and secure removal of frustrating moles together with aggravating skin tags and fatty swellings and any kind of other benign developments. The medical method of Dr Phillips makes person count on with her capability to supply understandable info in addition to exceptional medical care solutions. The combination of her specialist history and contemporary devices enables Dr Phillips to provide top quality benign skin sore treatment which improves your skin's health and looks. Although sebaceous hyperplasia poses no wellness dangers, these sores occasionally look comparable to basal cell skin cancers. Specialist medical assessment ensures an appropriate medical diagnosis and appropriate management recommendations. Try to find spots that contain several shades of brownish, black, red, white, blue, or pink, as this variant can signify cancerous adjustments occurring within the skin cells. Shade adjustments in existing moles need to also trigger a professional analysis. Atypical moles hardly ever require to be gotten rid of as long as they do not show any of the [Fat Freezing Treatment](#) adjustments provided above, in which they may be precancerous moles and require to be eliminated today. If you notice any changes, it is worth calling your medical professional to make sure there is nothing to be concerned concerning. Watch the video listed below to discover the ABCDE policy for finding skin cancer cells. Surgical excision involves carefully eliminating the sore, often with a tiny margin of bordering tissue. The skin is after that sewn to close the injury and allow for ideal healing. This approach makes certain a full lesion elimination, specifically for larger or much deeper growths.

- Several sorts of benign sores will recover with time, though some, like birthmarks, exist for your entire life.

- Numerous colors or irregular circulation of shade within a solitary mole can be concerning.
- Lightening lotions containing retinoids or hydroquinone can minimize the look of these non-cancerous kinds of sun damage.
- As mentioned previously, an irregular mole can develop into a precancerous mole, especially cancer malignancy.
- This helpful acronym helps you remember the key attributes to expect when analyzing your skin.

Early detection of skin cancer dramatically enhances therapy success rates and lowers the requirement for extensive interventions. Don't wait to have dubious skin changes reviewed without delay by a skilled expert. Pay unique interest to areas with blurred or jagged boundaries that seem to discolor into the bordering skin rather than having clear limits. These uneven borders are frequently an early indication of cancer malignancy development. This convenient acronym aids you keep in mind the essential qualities to expect when examining your skin. Understanding these indications can assist you identify when it's time to seek professional evaluation. After the procedure, it prevails to experience light redness, crusting, or short-lived skin sensitivity. Recovering times vary depending on the type of procedure, but a lot of locations improve within a couple of days to a couple of weeks. If you have actually had skin cancer cells in the past, you go to risk for repeating skin cancer. Clinically referred to as acrochordons, skin tags usually appear in places where there's skin-on-skin rubbing, such as under the arms or busts, groin, and neck. Like seborrheic keratoses, they're pain-free unless inflamed by apparel or precious jewelry. Dr. Banda can eliminate skin tags for you in a brief office check out. A melanocytic naevus can be histologically identified as a junctional, compound, or facial naevus depending upon the location of nests of naevus cells. When captured early, the 5-year survival rate for many cancers mores than 90%, many thanks mostly to ACS. This technique uses controlled heat to get rid of or ruin the sore. Cryotherapy uses liquid nitrogen to freeze and damage uncommon cells.

## **Adjustments In Moles**

In the end, it can be challenging for individuals to discriminate in between a basic mole and a precancerous skin lesion or precancerous mole. As a result of this, it is important to conduct comprehensive skin tests on a regular basis. If there are any kind of questions or concerns, schedule an appointment with a skilled health and wellness expert.

## **When To Make A Dermatology Consultation**

Dermatology companies utilize a number of secure and efficient techniques for the elimination of skin lesions. To manage your danger, it's smart to check your moles for changes and ask your healthcare provider to do a comprehensive skin exam when you have a physical exam. Probably the most crucial element to consider is alter with time in any skin sore. Any kind of obvious development in a mole's size, form, color, elevation, or signs like itching, inflammation, or bleeding must raise problems. While size alone doesn't identify whether a mole is malignant, melanomas commonly enlarge than benign moles. Display any kind of area that surpasses this size limit or a smaller mole that begins growing rapidly.